Journal of Surgery and Medicine

A rare acute abdomen case: Acute appendicitis in a patient with situs inversus totalis

Nadir görülen bir akut batın olgusu: Situs inversus totalisli hastada akut apandisit

Mustafa Yeni 1, Rıfat Peksöz 2, Ali Dablan 3, Esra Dişçi 4

1 Department of General Surgery, Horasan State Hospital, Erzurum, Turkey

² Department of General Surgery, Malazgirt State Hospital, Muş, Turkey

³ Department of Radiology, Horasan State Hospital, Erzurum, Turkey

⁴ Department of General Surgery, Atatürk University Faculty of Medicine, Erzurum, Turkey

ORCID ID of the author(s)

MY: 0000-0003-2384-2094 RP: 0000-0003-4658-5254 AD: 0000-0003-4198-4416 ED: 0000-0003-3657-3620

Corresponding author / Sorumlu yazar: Rıfat Peksöz

Address / Adres: Malazgirt Devlet Hastanesi, Genel Cerrahi Anabilim Dalı, Muş, Türkiye e-Mail: kemal_peksoz@hotmail.com

Informed Consent: The authors stated that the written consent was obtained from the patient presented with images in the study. Hasta Onamı: Yazar çalışmada görüntüleri sunulan hastadan yazılı onam alındığını ifade etmistir.

Conflict of Interest: No conflict of interest was declared by the authors.

Çıkar Çatışması: Yazarlar çıkar çatışması bildirmemişlerdir.

Financial Disclosure: The authors declared that this study has received no financial support. Finansal Destek: Yazarlar bu çalışma için finansal destek almadıklarını beyan etmişlerdir.

> Published: 10/11/2019 Yayın Tarihi: 11.10.2019

Copyright © 2019 The Author(s)

COPYTIGHT © 2017 ITE AUMOT(S)

Published by JOSAM

This is an open access article distributed under the terms of the Creative Commons Attribution-Non Commercial-Nobervatives License 4.0 (CC BY-NC-ND 4.0) where it is permissible to download, share, remix, transform, and buildup the work provided it is properly cited. The work cannot be used commercially without permission from the journal.



Acute appendicitis is the most frequent disease requiring urgent surgery in the world. It may sometimes occur in atypical locations, such as the lower left quadrant of the abdomen. If previously unknown, some conditions such as situs inversus totalis make diagnosing acute appendicitis difficult. In those cases, surgeons primarily consider diverticulitis, gynecological diseases, or urinary pathologies, which present with lower left quadrant pain. Direct abdominal radiography, ultrasonography and computed tomography are the auxiliary imaging methods in the diagnosis of the disease. Dextrocardia and the observation of the gastric fundus gas in the right quadrant in direct abdominal radiograph are key features of situs inversus totalis. Considering the anatomical variation, laparoscopic exploration is recommended in these patients. We hereby present a forty-eight-year-old female patient with situs inversus totalis who was diagnosed with acute appendicitis.

Keywords: Acute appendicitis, Situs inversus totalis, Left lower quadrant pain, Computed tomography

Öz

Akut apandisit dünyada acil cerrahi gerektiren en sık hastalıktır. Akut apandisit bazen karnın sol tarafi gibi atipik yerlerde karşımıza çıkabilir. Situs inversus totalisde akut apandisit tanısını koymada zorluk oluşturabilecek durumlardan biridir. Situs inversuslu hastalarda eğer daha önce hastalığın tanısı bilinmiyorsa apendiks normal pozisyonda yerleşmediğinden apandisitin tanısı zordur. Cerrahlar öncelikle sol alt kadran ağrısı yapan divertikülit, jinekolojik hastalıklar veya üriner patolojileri düşünürler. Direk grafi, ultrasonografi, bilgisayarlı tomografi hastalık tanısında yardımcı radyolojik yöntemlerdir. Direkt grafilerde dekstrokardi ve mide fundus gazının sağda izlendiği durumlarda hastalıktan süphelenilmelidir. Situs inversuslu hastalarda daha iyi eksplorasyon sağlayarak ayırıcı tanıyı yapmak ve anatomik varyasyon olabileceği de göz önünde tutularak laparoskopik cerrahi yapılması önerilmektedir. Bu olgu sunumunda tetkik edildikten sonra akut apandisit tanısı konulan sitüs inversus totalisli kırk sekiz yaşında kadın hastanın tanı ve tedavi süreci literatür esliğinde tartısıldı.

Anahtar kelimeler: Akut apandisit, Situs inversus totalis, Sol alt kadran ağrısı, Bilgisayarlı tomografi

Introduction

Acute appendicitis is the most frequent disease requiring urgent surgery in the world [1]. Despite a usually typical anamnesis and physical examination findings, it may be wrongly or tardily diagnosed [2]. If previously unknown, some conditions such as situs inversus totalis (SIT) make diagnosing acute appendicitis difficult. SIT occurs when intraabdominal organs turn 270° clockwise during embryonic development [3]. The prevalence of acute appendicitis in SIT patients is similar to that in the general population, which is between 0.001% and 0.01% [4,5].

In patients with SIT, the diagnosis of other diseases, such as acute myocardial infarction, may also be delayed due to the reverse placement of the organs, which increases morbidity and mortality. Previous knowledge about the condition is critical to take measures against undesired clinical and surgical complications [6].

This case presentation discusses the diagnosis and treatment process of the forty-eightyear-old female patient with SIT who was diagnosed with acute appendicitis.

Case presentation

The forty-eight-year-old female patient arrived at the emergency department with complaints of abdominal pain in the lower left quadrant and appetite loss that began 12 hours ago. Physical examination revealed slight abdominal distention, pain and rebound in the lower left abdominal quadrant. There was no defense. She was incidentally diagnosed with SIT 2 years ago during her follow-ups for pregnancy. Her white blood cell count was 13.01x10³/mm³. Computerized tomographic imaging of the abdomen revealed an edematous tubular structure, with a wallthickness of 8 mm, extending from the cecum to the pelvis (Figure 1d), which was consistent with acute appendicitis. The liver was observed on the left while the spleen and the stomach were located on the right (Figure 1b, 1c). Electrocardiogram (ECG) and posteroanterior lung x-ray findings of the patient were compatible with dextrocardia: Right axis deviation, global negativity in D1 AVL and AVR, positive QRS complex, positive P, T waves with poor R progression and deep S loss in precordial derivations. All findings pointed to Situs Inversus Totalis. Laparoscopic exploration was planned, however, appendectomy under spinal anesthesia was preferred due to the patient's Mallampati Class IV airway, which may have caused intubation difficulty. Abdomen was accessed via the paramedian incision made in the left lower quadrant. The appendix was hyperemic and edematous with a thickened wall as it extended into the pelvis (Figure 2). Appendectomy was performed. The patient was discharged uneventfully on the 3rd postoperative day. A written informed consent form was obtained prior to the operation.

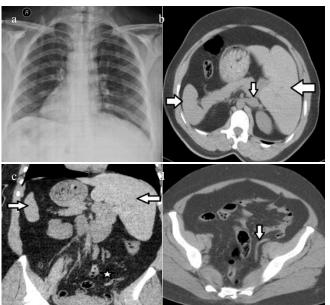

Figure 1: a: Dextrocardia in PA lung x-ray, b: Liver located on the left (right arrow), VCI located on the left (downward arrow), spleen (left arrow) located on the right, c: Liver located on the left (right arrow) and spleen located on the right (left arrow), inflamed appendix (star) in the lower left quadrant, d: Blind-ending of the inflamed appendix on the left lower quadrant

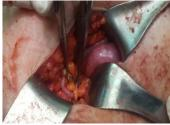

Figure 2: The appendix as visualized during the operation

Discussion

Sixty percent of patients with appendicitis present with pain originating from the umbilical region, which later migrates to the lower right quadrant, loss of appetite, nausea, vomiting, constipation, and sometimes diarrhea [7]. Although the appendix is usually located in the right lower quadrant, in rare cases such as SIT or intestinal malrotation, it may be found in the lower left abdominal quadrant [8]. Various other conditions may cause lower left abdominal pain, i.e., sigmoid diverticulitis, abdominal aortic dissection, cystitis, renal colic, prostatitis, testicular torsion, intestinal obstruction, incarcerated hernia, and psoas abscess.

In SIT, which is usually incidentally diagnosed, the organs are arranged in the mirror image of their normal locations [10]. Direct abdominal radiography, ultrasonography and computed tomography are the auxiliary diagnostic imaging methods [11]. In direct x-ray imaging, dextrocardia and observation of the gastric fundus gas on the right side of the patient lead to the diagnosis of SIT. In our patient, we crosschecked the direct abdominal x-ray findings with computerized tomographic images. Dextrocardia has specific electrocardiogram findings: Reverse P and T waves in D1, and poor R progression between V1-V6 [12]. The ECG findings of our patient were typical for dextrocardia.

In patients with Situs Inversus Totalis, loss of appetite, nausea, diarrhea, pain originating from the umbilical region, leukocytosis, defense and/or rebound in the lower left abdominal quadrant may be associated with acute appendicitis [13]. In our case, acute appendicitis was diagnosed with physical examination and radiological evaluation, after which it was verified with surgery. Considering anatomical variations, laparoscopic exploration is the preferred surgical treatment in SIT patients [14]. Open appendectomy was obligatory in our patient due to difficult intubation.

Conclusion

In evaluating pain in the lower left quadrant, physicians should be mindful of acute appendicitis in patients with rare conditions such as Situs Inversus Totalis and always bear in mind the possibility of an atypically placed appendix.

References

- Sammalkorpi HE, Mentula P, Leppäniemi A. A new adult appendicitis score improves diagnostic accuracy of acute appendicitis-a prospective study. BMC Gastroenterology. 2014;14:114.
- Merter A, Bilecik T, Mayır B, Doğan U, Koç Ü, Oruç T. Laparoscopic Appendectomy in a Patient with Situs Inversus Totalis: Case Report. FÜ Sağ Bil Tıp Derg. 2014;28(3):145.
- Jaffe BM, Berger DH. The appendix. In: Brunicardi FC, Andersen KD, Billiar RT, Dunn LD, Hunter GC, Pollock RE, editors. Schwartz's Principles of Surgery. 8th ed. New York: McGraw-Hill; 2005. p. 1119-1137.
- Akbulut S, Ulku A, Senol A, Tas M, Yagmur Y. Left-sided appendicitis: Review of 95 published cases and a case report. World J Gastroenterol. 2010;16:5598-602.
- Oh JS, Kim KW, Cho HJ. Left-sided appendicitis in a patient with situs inversus totalis. J Korean Surg Soc. 2012;83:175-8.
- Koç A, Sönmez Y, Balaban O. Anaesthetic Management for Appendectomy in a Patient with Situs Inversus Totalis. Turkish Journal of Anesthesia & Reanimation. 2016;44:105-7.
- Karagülle E, Türk E, Yildirim E, Moray G. A rare cause of left lower quadrant abdominal pain: acute appendicitis with situs inversus totalis. Turkish Journal of Trauma & Emergency Surgery. 2010;16:268-70.
- Kamiyama T, Fujiyoshi F, Hamada H, Nakajo M, Harada O, Haraguchi Y. Left-sided acute appendicitis with intestinal malrotation. Radiation Medicine. 2005;23:125-7.
- Nelson MJ, Pesola GR. Left lower quadrant pain of unusual cause. The Journal of Emergency Medicine. 2001;20:241-5.
- Sands SS, Taylor JF. Prescreen evaluation of situs inversus patients. International surgery 2001;86:254-8.
- Yaghan RJ, Gharaibeh KI, Hammori S. Feasibility of laparoscopic cholecystectomy in situs inversus. Journal of Laparoendoscopic & Advanced Surgical Techniques. 2001;11:233-2.
 Pomporana DA. FEG. finding associated with cities inversus. Journal of Emperancy.
- Demangone DA. EKG findings associated with situs inversus. Journal of Emergency Medicine 2004;27:179-81.
- Unal O, Haberal K, Çolak A. Left sided acute appendicitis in a patient with situs inversus totalis, Türk Radyoloji Derg. 2018;37(1):13-5.



Yılmaz Ö, Bayrak V, Çallı İ, Demir A. Differential Diagnosis in Left Lower Quadrant Pain: Acute Appendicitis in Patients with Situs Inversus. Sakarya Med J. 2014;4(2):93-5.

This paper has been checked for language accuracy by JOSAM editors.

The National Library of Medicine (NLM) citation style guide has been used in this paper.

Suggested citation: Patrias K. Citing medicine: the NLM style guide for authors, editors, and publishers [Internet]. 2nd ed. Wendling DL, technical editor. Bethesda (MD): National Library of Medicine (US); 2007-[updated 2015 Oct 2; cited Year Month Day]. Available from: http://www.nlm.nih.gov/citingmedicine