Journal of Surgery and Medicine --ISSN: 2602-2079

Diffuse idiopathic pulmonary neuroendocrine cell hyperplasia associated with bronchiectasis: A rare case

Bronşektazi zemininde gelişen diffüz idiyopatik pulmoner nöroendokrin hücre hiperplazisi: Nadir rastlanan bir olgu

İsmail Ağababaoğlu¹, Bülent Koçer², Filiz Banu Çetinkaya Ethemoğlu³

 ¹ Department of Thoracic Surgery, Yıldırım Beyazıt University, Yenimahalle Research and Training Hospital, Ankara, Turkey
² Department of Thoracic Surgery, Ankara Numune Hospital Research and Training Hospital, Ankara, Turkey
³ Department of Anesthesiology and Reanimation, Yıldırım Beyazıt University Yenimahalle Education and Training Hospital, Ankara, Turkey

> ORCID ID of the author(s) İA: 0000-0002-8848-7129 BK: 0000-0002-7344-9859

> BK: 0000-0002-7344-9859 FBÇE: 0000-0002-9321-3309

Corresponding author / Sorumlu yazar: Ismail Ağababaoğlu Address / Adres: Yıldırım Beyazıt University, Yenimahalle Research and Training Hospital, 06370, Batıkent, Ankara, Türkiye e-Mail: ismailagababaoglu@gmail.com

Informed Consent: The authors stated that the written consent was obtained from the patient presented with images in the study. Hasta Onam: Yazar çalışmada görüntüleri sunulan hastadan yazılı onam alındığını ifade etmiştir.

Conflict of Interest: No conflict of interest was declared by the authors. Çıkar Çatışması: Yazarlar çıkar çatışması bildirmemişlerdir.

Financial Disclosure: The authors declared that this study has received no financial support. Finansal Destek: Yazarlar bu çalışma için finansal destek almadıklarını beyan etmişlerdir.

Previous presentation: The study was presented at 7th National Lung Cancer Congress Antalya, Turkey, 24-27 November 2016

> Published: 7/2/2019 Yayın Tarihi: 02.07.2019

Copyright © 2019 The Author(s) Published by JOSAM This is an open access article distributed under the terms of the Creative Commons Attribution-Non Commercial-NOBerivatives License 4.0 (CC BY-NC-ND 4.0) where it is permissible to download, share, remix, transform, and buildup the work provided it is properly cited. The work cannot be used commercially without permission from the journal.



Abstract

Diffuse idiopathic pulmonary neuroendocrine cell hyperplasia is the precursor neuroendocrine tumor proliferations comprising extended focal extraluminal nodules in whole lung occasionally or limited to the bronchial or bronchiolar walls. A 30-year old patient who underwent lower left lobectomy due to the extended saccular bronchiectasis was presented. Histopathological examination of the surgical specimen revealed diffuse idiopathic pulmonary neuroendocrine cell hyperplasia associated with bronchiectasis.

Keywords: Diffuse idiopathic pulmonary neuroendocrine cell hyperplasia, Bronchiectasis, Surgery

Öz

Nöroendokrin hücre hiperplazisi çoğunlukla havayolu mukozasında bazal membranı penetre etmeyecek şekilde ortaya çıkan nadiren tüm akciğerde yaygın odaksal ekstralüminal nodül oluşturan nöroendokrin tümör öncülü proliferasyonlardır. Bu çalışmada 30 yaşında, genişletilmiş sakküler bronşektazi nedeniyle opere edilen ve cerrahi spesmenin histopatolojik değerlendirmesinde ek olarak diffüz idiyopatik pulmoner nöroendokrin hücre hiperplazisi saptanan olgu sunuldu.

Anahtar kelimeler: Diffüz idiyopatik pulmoner nöroendokrin hücre hiperplazisi, Bronşektazi, Cerrahi

Introduction

There are numerous neuroendocrine cells within the bronchial and bronchiolar epithelium of normal lung tissue. A reactive neuroendocrine cell proliferation is observed in chronic pulmonary inflammation. Neuroendocrine cell hyperplasia is commonly seen without penetrating the basement membrane of the airway mucosal. Diffuse idiopathic pulmonary neuroendocrine cell hyperplasia (DIPNECH) are the precursor neuroendocrine tumor proliferations comprising extended focal extraluminal nodules in whole lung occasionally or limited to the bronchial or bronchiolar walls [1]. Neuroendocrine cell hyperplasia and tumorlets are frequently detected in the surrounding scar tissues and bronchiectasis and emphysematous areas, and during the microscopic examination of surgical specimens or autopsy materials.

In this report, a male diagnosed with DIPNECH associated with bronchiectasis in his histopathological examination of surgical specimen and who underwent surgery due to bronchiectasis, was presented.

Case presentation

While a 30-year-old male with a history of smoking 15 packs of cigarette/year and obesity (Body mass index: 30 kg/m^2) and not having any additional systemic disease was assessed in a center, he was transferred to us as an extended saccular bronchiectasis in the lower left lobe of his lung was detected on computed tomography of the thorax.

He did not complain of flushing, hypertensive attack, tachycardia and diarrhea. Surgical operation was planned through the complaint of hemoptysis and extended saccular bronchiectasis. Extended bronchiectasis was detected in the lower left lobe during the surgery and lower left lobectomy was performed. Mediastinal lymph node dissection was not added as malignity was not considered.

Pathology results revealed one nodular tumor with a diameter of 3 mm on the specimen of extended saccular bronchiectasis obtained by lower left lobectomy material. DIPNECH was detected in consequence of lam revision performed at the out-center hospital. No CD56+, Chromogranin A, Synaptophysin + Ki-67 5% Mitosis were found in the pathological examination (Figure 1).

The decision of applying chemotherapy or radiotherapy were not taken during the council of thoracic oncology and only follow-up was recommended. Our case was followed-up for 17 months without any complaint.

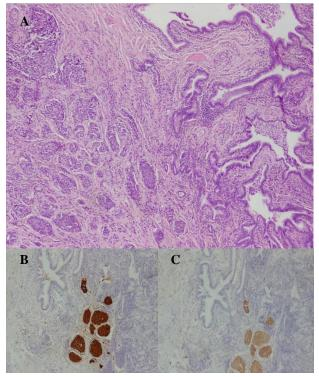

Figure 1: A: Neuroendocrine cells in small groups as well as bronchial structures. Neuroendocrine determinants are positive in the immunohistochemical study of Chromogranine (B) and Synaptophysizine (C).

Discussion

DIPNECH is a rare clinicopathological condition. Pulmonary neuroendocrine cell hyperplasia is defined as an adaptive response to chronic hypoxia in smokers or in subjects living at high altitudes [1].

Pulmonary tumorlets are defined as nodular proliferation of organoid pattern in bronchioles and originated

from Kulchitsky cells. They are accidentally seen in the damaged lungs due to chronic apses, granulomatous inflammation, emphysema, infarction or similar chronic disease associated with bronchiectasis or other pulmonary sequestrations. It has been asserted that carcinoid tumorlets might be developed as a secondary response to hypoxic stress in the pathologies of bronchiectasis and sequestration [2].

It should be considered that pulmonary tumorlets must be examined as pulmonary neuroendocrine tumors and they might show intraepithelial neoplastic transformation to carcinoid. Therefore, although the primary reason of pulmonary tumorlet is benign, these patients must be followed-up for lymphatic metastasis as in patients with carcinoid [3].

Tumorlet and peripheral carcinoid are rarely associated with metastasis and lymphoid invasion. Of the typical carcinoid tumors, 4-11% tend to metastasis to the lymph nodes [4,5]. Tumorlets were classified as benign preinvasive lesions in the histopathological classification of World Health Organization (WHO) [6]. So ever, tumorlets are accepted as benign tumors, there are cases with metastasis to the lymph nodes [7,8].

The association of bronchiectasis, tumorlet and DIPNECH, which was detected in our case as well, might also trigger premalignant lesions, except the common complications, such as hemoptysis due to bronchiectasis and recurrent infections. Therefore, it should be kept in mind that early surgical therapy will prevent recurrent symptoms and further malignancies by detecting premalignant tumors at the onset of disease, in bronchiectasis patients not responding to medical therapy.

References

- Travis W, Brambilla E, Muller-Hermelink H, Harris CC, eds. Pathology and genetics: tumors of the lung, pleura, thymus and heart. World Health Organization classification of tumors. Lyon, France: IARC, 2004. doi: 10.1097/JTO.0000000000000630.
- Dewan M, Malatani TS, Osinowo O, Al-Nour M, Zahrani ME. Lessons to be learned: a case study approach carsinoid tumorlets associated with diffuse bronchiectasis and intralobar sequestration. J R Soc Promot Health. 2000;120(2):192-5. doi: 10.1177/146642400012000310
- Erbey A, Karadağ N, Ulutaş H, Kuzucu A, Soysal Ö. Multifocal tumorlets and a carcinoid tumor associated with bronchiectasis. Journal of Clinical and Experimental Investigations. 2012;3(2):273-6. doi: 10.5799/ahinjs.01.2012.02.0159
- Garcia-Yuste M, Matilla JM, Alvarez-Gago T, Spanish Multicenter Study of Neuroendocrine Tumors of the Lung of the Spanish Society of Pneumonology and Thoracic Surgery (EMETNE-SEPAR). Prognostic factors in neuroendocrine lung tumors: a Spanish Multicenter Study. Ann Thorac Surg. 2000;70(2):258-63.
- Cardillo G, Sera F, Di Martino M, Graziano P, Giunti R, Carbone L et al. Bronchial carcinoid tumors: nodal status and long-term survival after resection. Ann Thorac Surg. 2004;77(12):1781-5. doi:10.1016/j.athoracsur.2003.10.089
- 6. Kerr KM. Pulmonary preinvasive neoplasia. J Clin Pathol 2001;54(2):257-71.
- Demirağ F, Altınok T. Pulmonary and peribronchial lymph node tumorlets: report of a case and review of the literature. Tumori. 2003;89(4):455-7.
 D'Agati VD. Perzin KH. Carainoid tumorlets. Solution of the second second second second second second second second second second second second second second second second second second second second second second second second second second second second second second second second second second second second second second second second second second second second second second second second second second second second second second second second second second second second second second second second second second second second second second second second second second second second second second second second second second second second second second second second second second second second second second second second second second second second second second second second second second second second second second second second second second second second second second second second second second second second second second second second second second second second second second second second second second second second second second second second second second second second second second second second second second second second second second second second second second second second second second second second second second second second second second second second second second second second second second second second second second second second second second second second second second second second second second second second second second second second second second second second second second second second second second second second second second second second second second second second second second second second second second second second second second second second second second second second second second second second second second second second second second second second second second second second second second second se
- 8. D'Agati VD, Perzin KH. Carcinoid tumorlets of the lung with metastasis to a peribronchial lymph node: Report of a case and review of the literature. Cancer. 1985;55(12):2472-6.

The National Library of Medicine (NLM) citation style guide is used in this paper.

Suggested citation: Patrias K. Citing medicine: the NLM style guide for authors, editors, and publishers [Internet]. 2nd ed. Wendling DL, technical editor. Bethesda (MD): National Library of Medicine (US); 2007-[updated 2015 Oct 2; cited Year Month Day]. Available from: http://www.nlm.nih.gov/citingmedicine