Journal of Surgery and Medicine

e-ISSN: 2602-2079

Annular pancreas: A rare cause of duodenal obstruction

Anüler pankreas: Duodenal obstrüksiyonun nadir bir nedeni

Moussa Sylla¹, Pierlesky Elion Ossibi¹, Ismael Dandakoye Soumana¹, Somuah Tenkorang², Karim Ibn Majdoub¹, Imane Toughrai¹, Khalid Mazaz¹

¹ Department of Visceral Surgery, Hassan II University Hospital, Fez. Morocco
² Department of Urology, Hassan II University Hospital, Fez, Morocco

> ORCID ID of the authors MS: 0000-0002-5739-7382 PEO: 0000-0003-2716-4518 IDS: 0000-0003-2451-4199 ST: 0000-0001-5657-7253 KIM: 0000-0001-7567-7253 KIM: 0000-0001-779-7802

Corresponding author / Sorumlu yazar: Moussa Sylla

Address / Adres: Department of Visceral Surgery, Hassan II University Hospital, Fez. Morocco e-Mail: syllams&@yahoo.fr

Informed Consent: The author stated that the written consent was obtained from the patient presented in the study.

Hasta Onamı: Yazar çalışmada sunulan hastadan yazılı onam alındığını ifade etmiştir.

Conflict of Interest: No conflict of interest was declared by the authors. Çıkar Çatışması: Yazarlar çıkar çatışması bildirmemişlerdir.

Financial Disclosure: The authors declared that this study has received no financial support. Finansal Destek: Yazarlar bu çalışma için finansal destek almadıklarını beyan etmişlerdir.

> Received / Geliş tarihi: 13.09.2018 Accepted / Kabul tarihi: 04.10.2018 Published / Yayın tarihi: 11.10.2018

Copyright © 2018 The Author(s) Published by JOSAM This is an open access article distributed under the terms of the Creative Commons Attribution-Non Commercial-NoDerivatives License 4.0 (CC BY-NC-ND 4.0) where it is permissible to download, share, remix, transform, and buildup the work provided it is properly cited. The work cannot be used commercially without permission from the journal.



Abstract

Annular pancreas is a rare congenital anomaly. It occurs in 1 in 20,000 of the population. Annular pancreas clinically manifests as digestive stenosis which may be complicated with peptic ulcer. Digestive derivation surgery remains the essential treatment for annular pancreas. We report the case of an 18-year-old female patient with duodenal stenosis caused by an annular pancreas. **Keywords**: Annular pancreas, Duodenal obstruction, Congenital

Öz

Anüler pankreas nadir bir konjenital anomalidir. Nüfusun 20.000'inde 1'de görülür. Annüler pankreas klinik olarak peptik ülser ile komplike olabilen sindirim darlığı olarak kendini gösterir. Sindirim sistemi cerrahisi, anüler pankreas için temel tedavi olmayı sürdürmektedir. Bu yazıda, duodenal darlığı olan ve anüler pankreasın neden olduğu 18 yaşında bir kadın hasta sunuldu.

Anahtar kelimeler: Anüler pankreas, Duodenal tıkanıklık, Konjenital

Introduction

Annular pancreas occurs in 1 in 20 000 of the population. It develops during the fifth week of embryonic development when two lobes of a bilobed ventral pancreatic bud migrate in opposite directions around the duodenum [1]. The anatomy of annular pancreas was first described in 1818 by Tiedman but its name was first attributed in 1862 by Ecker [2]. About two-thirds of cases with annular pancreas remain asymptomatic for life, but several complications such as acute pancreatitis, duodenal stenosis, peptic ulceration, and chronic pancreatitis have been associated with this anomaly [3]. We report the case of an 18-year-old female patient with duodenal obstruction caused by an annular pancreas.

Case presentation

An 18 year old female patient was admitted for late postprandial vomiting associated with an altered level of consciousness. She had a history of being hospitalized a year ago for dehydration caused by chronic vomiting disorders in a context of apyrexia and general condition retention. Clinical examination found a confused (Glasgow score= 13), dehydrated, afebrile patient with stunted growth, tachycardia (110 beats per minute). Abdominal examination revealed a non-distended, supple and painless abdomen. There was no palpable mass. Laboratory investigation revealed the following: hyponatremia (Na=115 mEq/ l), hypokalemia (K=1.6 mEq / l) and renal insufficiency (Blood urea nitrogen=1.89 g / l and creatinine=36 mg / l). Upper gastrointestinal fibroscopy showed significant stasis with the presence of impassable post bulbar stenosis which was dilated with a balloon dilator revealing a normal duodenal mucosa. Abdominal computed tomography (CT) scan showed the head of the pancreas surrounding the pyloric region, D1 and part of D2 causing stenosis without suspected digestive thickening with a gastric distension (Figure 1).

The patient was consenting to her surgical management after being informed of her illness. The surgical procedure consisted of an omega loop gastric bypass (gastrojejunal anastomosis). The postoperative course was unremarkable.

How to cite / Attf için: Sylla M, Ossibi PE, Soumana ID, Tenkorang S, Majdoub KI, Toughrai I, Mazaz K. Annular pancreas: A rare cause of duodenal obstruction. J Surg Med. 2019;3(1):103-104.

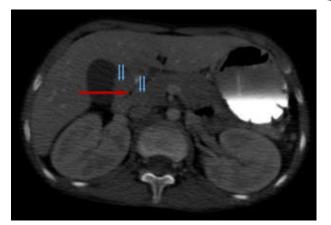

Figure 1: Blue arrow: CT image showing the head of the pancreas surrounding D2, Red arrow: CT image of the D2 $\,$

Discussion

Annular pancreas is a rare congenital anomaly. It is second the most common congenital anomaly of the pancreatic ducts after pancreas divisum. Its prevalence varies between 5-15 / 100,000 adults on an autopsy series, 1 in 250 on a retrograde endoscopic cholangiopancreatography study (ERCP). The prevalence rate between infants and adults is approximately 0.008% vs. 0.005%, respectively [4].

Many theories have sought to explain its embryological basis; however, no consensus has yet been reached regarding the exact mechanism of aberration. More recently, molecular investigations have shed light on some of these theories, confirming the origination of annular tissue from the ventral pancreatic bud. These studies highlight the role of the hedgehog signaling pathway in the development of this anomaly. Overexpression of the ventral-specific gene transmembrane 4 superfamily member 3 (tm4sf3) has also been associated with annular formation [5].

The ring of normal pancreatic tissue produces symptoms when it obstructs the duodenum. It has been estimated that only about 33% of the cases are symptomatic. 50% of patients present in the pediatric age group, 86% of these present in the neonatal period. In adults, annular pancreas usually presents between age 20 and 50 and is most commonly associated with abdominal pain and gastric outlet obstruction, secondary to duodenal stenosis. Additional presentations including pancreatitis, peptic ulcer disease and obstructive jaundice have been reported. Annular pancreas associated with a pancreatic tumor has also been reported. The diagnosis is usually made with computed tomography scanning and confirmed with upper gastrointestinal contrast fluoroscopy [6]. The imaging finding of pancreatic tissue with posterolateral extension to the duodenum in a patient with suspected chronic pancreatitis or gastric outlet obstruction or the finding of a crocodile jaw appearance of the pancreatic head should raise concern about the presence of annular pancreas [7].

Gastric bypass surgery remains the treatment of choice for annular pancreas: the duodenal ring must not be cut because it contains a pancreatic duct which complicated into a pancreatic fistula when ruptured. Duodenojejunostomy is most effective in treating duodenal stenosis which is sometimes associated peptic ulcer. Gastroenterostomy is more rarely proposed cephalic duodenopancreatectomy remains exceptional for this disease [8].

Conclusion

Annular pancreas is a rare congenital malformation. Its diagnosis is difficult to establish but it must be considered in adults with duodenal obstruction even in ulcer cases that do not respond to medical treatment, especially when it recurs despite the endoscopic dilation. The treatment of choice is surgery for annular pancreas.

References

- Lim J, Porter L, Varia H, Pettit S. Annular pancreas causing duodenal obstruction in an adult. BMJ Case Reports. 2017 April; doi:10.1136/bcr-2017-219839.
- Kiernan PD, Remine SG, Kiernan PC, Remine WH. Annular pancreas. Mayo clinic experience from 1957 to 1976 with review of the literature. Arch Surg. 1980 January; 115(1):46-50. doi:10.1001/archsurg.1980.01380010038007.
- Jiménez-Romeroab C, Manriquea A, Justo I. Annular pancreas as graft for pancreas transplantation. Technical considerations and long-term follow-up of two successful. Wiley journal. 2017 April; https://doi.org/10.1111/tri.12963.
- Saghir A, Motarjem P, Kowal AJ, Midkiff B. Annular pancreas: Radiologic features of a case with recurrent acute pancreatitis. Jornal of Radiology Case Reports. 2011 November; 6(3): 459. doi: 10.2484/rcr.v6i3.459
- Etienne D, John A, Menias CO, Ward R, Tubbs RS, Loukas M. Annular pancreas: A review of its molecular embryology, genetic basis and clinical considerations. Annals of Anatomy. 2012 May;194:422-8. DOI: 10.1016/j.aanat.2012.04.006
- Mahdi B, Selim S, Hassen T, Mongi1 MM, Fadhel CM, Fathi C, Sadok S. A rare cause of proximal intestinal obstruction in adults - annular pancreas: a case. Panafrican Medical Journal. 2011 December;10:56.
- Sandrasegaran K, Patel A, Fogel EL, Zyromski NJ. Annular Pancreas in Adults. American Journal of Roentgenology. 2009 August;193:455-60.
- Heyries L, Sahel J. Congenital anomalies of the pancreas. EMC (Elsevier Masson SAS, Paris), Hépatologie. 2010 May;7-102:A-15 Doi: 10.1016/S1155-1976(10)50251-1